



Title: Retinal INL thickness in multiple sclerosis: a mere marker of neurodegeneration?

Running head: INL thickness in multiple sclerosis

Christian Cordano, MD PhD<sup>1</sup>, Hao H Yiu<sup>2</sup>, Frederike C Oertel MD<sup>1</sup>, San Francisco MS-EPIC Team, Jeffrey M. Gelfand MD MAS<sup>1</sup>, Stephen L. Hauser MD<sup>1</sup>, Bruce A. C. Cree MD PhD MAS<sup>1</sup>, Ari J. Green MD MCR<sup>1</sup>.

1 UCSF Weill Institute for Neurosciences, Department of Neurology, University of California, San Francisco, San Francisco, CA, United States;

2 Department of Biology, University of Maryland. College Park, MD. United States.

Key words: inner nuclear layer (INL), optical coherence tomography (OCT), multiple sclerosis, cohort.

Corresponding author:

Ari Green, 675 Nelson Rising Lane, San Francisco, CA 94158, Weill Institute for Neurosciences, Sandler Neurosciences Building, tel: 415.595.2795, agreen@ucsf.edu

Title character count: 80

Running head character count: 35

Manuscript word count: 400

This article has been accepted for publication and undergone full peer review but has not been through the copyediting, typesetting, pagination and proofreading process which may lead to differences between this version and the Version of Record. Please cite this article as doi: 10.1002/ana.25933

Dear Editor,

We read with great interest the paper by Sotirchos et al. (2020)<sup>1</sup> in the June issue of Annals of Neurology describing retinal atrophy in multiple sclerosis (MS). Although we found their results generally consistent with data from our deeply-phenotyped observational cohort (UCSF EPIC),<sup>2</sup> their described pattern of inner nuclear layer (INL) change differs significantly from our own findings. Sotirchos reported that increasing age is associated with increasingly rapid INL thinning, a finding most prominent in progressive MS patients. This suggests that at every age patients are losing INL thickness, which therefore prompts their interpretation of INL as reflecting neurodegeneration from the earliest stage of disease. This does not comport with our observations. We performed the same analysis in 517 patients, 466 RMS (97 CIS, 369 RR), and 51 PMS (30 PP, 21 SP), excluding eyes with a history of optic neuritis, to similarly assess for interactions<sup>3</sup> between age at first visit and disease course on INL thickness changes using a multilevel linear model. Our RMS patients (70% female) had a low EDSS score [median (inter-quartile range):1.5(1)], age [mean  $\pm$ SD:44.4 $\pm$ 10.8)], disease duration [median(IQR) 9(12) years] and follow-up time [median (IQR) 4.34 [3.1] years], while progressive MS patients (57% females) had higher EDSS [median (IQR): 4(2.5)], age [mean±SD:54.2±9.8], disease duration [median(IQR) 11(19) years] and similar follow up time [median(IQR) 4.1(2.6)] at baseline.

For both our younger relapsing and progressive subjects, we observed evidence of prominent INL thickening during the first phase of the disease – a phenomenon which evolves to the loss described by Sotirchos only at older ages(fig 1). Earlier reports noted cystic changes and increased volume in the INL, 4.5 and we propose an integrated model that synthesizes all available data including the observation that swelling might be most prominent during early disease when inflammation is most active. Later in the disease course the rate of thickening declines until such a time that atrophy begins to supersede the swelling. This means that rather than solely reflecting the progressive degenerative nature of MS, INL may evidence early inflammation followed by later neurodegeneration. In contrast to Sotirchos et al.(fig 1.b), our data may capture the early thickening of INL due to the characteristics of our cohort, including 97 MS patients in the few years after an initial demyelinating event. This means that taken together our data may help expand our understanding of what is happening in the INL across the entire disease course.

Potential Conflicts of Interest:

Nothing to report.

1 Sotirchos ES, Gonzalez Caldito N, Filippatou A, et al. Progressive Multiple Sclerosis Is Associated with Faster and Specific Retinal Layer Atrophy. Ann Neurol. 2020;87(6):885-896. doi:10.1002/ana.25738

- 2 University of California, San Francisco MS-EPIC Team, Cree BAC, Hollenbach JA, et al. Silent progression in disease activity-free relapsing multiple sclerosis. Ann Neurol. 2019;85(5):653-666. doi:10.1002/ana.25463
- 3 Long JA (2019). *interactions: Comprehensive, User-Friendly Toolkit for Probing Interactions*. R package version 1.1.0, <a href="https://cran.r-project.org/package=interactions">https://cran.r-project.org/package=interactions</a>.
- 4 Gelfand JM, Nolan R, Schwartz DM, et al. Microcystic macular oedema in multiple sclerosis is associated with disease severity. Brain. 2012;135(Pt 6):1786-1793. doi:10.1093/brain/aws098 5 Saidha S, Sotirchos ES, Ibrahim MA, et al. Microcystic macular oedema, thickness of the inner
- nuclear layer of the retina, and disease characteristics in multiple sclerosis: a retrospective study. Lancet Neurol 2012;11:963–972.

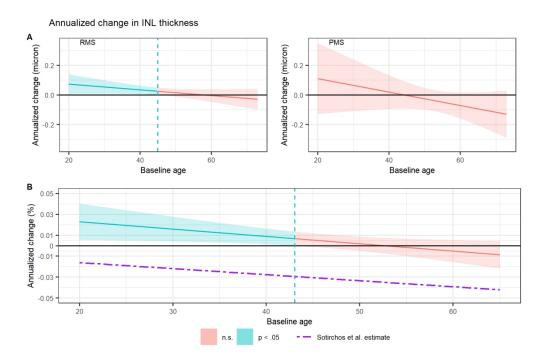

Simple slopes analysis showing interaction between age at first visit and change in INL thickness over time in (a) RMS and PMS patients and in (b) the whole cohort, comparing our results to the Sotirchos et al. model. Shaded regions represent 95% confidence intervals for annualized change in INL thickness and the dashed vertical lines represent upper bounds of baseline age where the annualized change is statistically significant (Johnson-Neyman interval).

169x112mm (300 x 300 DPI)