A purplish plaque and multiple nodules on the arm



Martina Burlando, MD, a,b Ilaria Salvi, MD, a,b Antonio Guadagno, MD, Emanuele Cozzani, MD, PhD, a,b and Aurora Parodi, MD^{a,b}

Key words: adnexal tumor; Brooke-Spiegler syndrome; eccrine spiradenoma; multiple; nodules.

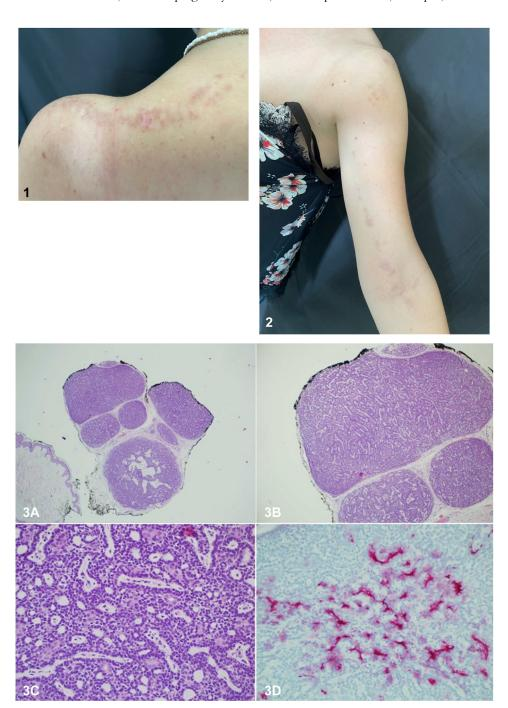

HISTORY

A 23-year-old woman presented for a purplish plaque located on the right shoulder and some nodules on the homolateral arm. She said that the first lesion had appeared at approximately 3 years of age, while the nodules had gradually appeared during childhood, with a proximodistal progression. The lesions were occasionally painful, in particular, the patient reported episodes of sharp arm pain at night.

On examination, the shoulder lesion was an indurated plaque of irregular shape (Fig 1). On the arm, multiple small (0.5-0.8 cm) nodules, bluish-purple in color were arranged in a linear pattern following Blaschko's line (Fig 2).

Two punch biopsies were obtained. Hematoxylin-eosin staining (Fig 3, *A-C*) and immunohistochemistry for carcinoembryonic antigen were performed (Fig 3, *D*).

Question 1: Given the history and images, what is the most likely diagnosis?

- A. Angioma serpiginosum
- **B.** Sporotrichosis
- C. Linear scleroderma
- **D.** Eccrine spiradenoma
- E. Venous malformation

Answers:

- **A.** Angioma serpiginosum Incorrect. Although angioma serpiginosum commonly occurs in female children and can present a blaschkoid pattern, it is a vascular lesion that appears as small reddish dots.
- **B.** Sporotrichosis Incorrect. Cutaneous sporotrichosis is a fungal infection characterized by red, pink, or purple bumps that appear along the course of lymphatic vessels. However, these lesions tend to enlarge over time and to ulcerate, so this diagnosis is not compatible with the stable nature of the described lesions.
- **C.** Linear scleroderma Incorrect. Linear scleroderma is a subtype of morphea, whicht typically presents in children and generally appears as a single unilateral lesion, often affecting a limb. The affected areas are often indurated to the touch. Although clinically plausible, this diagnosis was excluded by histopathology.

- **D.** Eccrine spiradenoma Correct. Eccrine spiradenoma is a rare benign tumor of eccrine sweat glands. It usually presents as a single tender nodule, typically on the neck and back. Eccrine spiradenomas typically appear in the second and third decade of life, and are more common in females. Multiple eccrine spiradenomas are rare and can be described as linear, zosteriform, nevoid, or blaschkoid in pattern. Histopathology demonstrates tumor lobules located in the subcutaneous tissue containing small cells with round hyperchromatic nuclei at the periphery of the lobules, and larger cells with vesicular nuclei and eosinophilic cytoplasm centrally.
- **E.** Venous malformation Incorrect. Venous malformations can appear as bluish, palpable, and painful masses, and, while present at birth, they can become evident later in life. This diagnosis was excluded by histopathology.

Question 2: What genetic syndrome is associated to this manifestation?

- **A.** Neurofibromatosis type 1
- **B.** Birt-Hogg-Dubé syndrome
- **C.** Brooke-Spiegler syndrome
- **D.** Cowden syndrome
- E. Sturge-Weber syndrome

From the Department of Dermatology, Dipartimento di scienze della salute - DISSAL, University of Genoa, Genova, Italy^a; IRCCS Ospedale Policlinico San Martino, Genova, Italy^b; and Pathology Unit, IRCCS Ospedale Policlinico San Martino, Genoa, Italy.^c

Funding sources: None.

IRB approval status: Not applicable.

Statement of ethics: Consent for the publication of all patient photographs and medical information was provided by the authors at the time of article submission to the journal stating that all patients gave consent for their photographs and medical information to be published in print and online and with the understanding that this information may be publicly available.

Correspondence to: Martina Burlando, MD, Ospedale Policlinico San Martino, via Pastore 1, Genoa, 16132, Italy. E-mail: martina. burlando@unige.it.

JAAD Case Reports 2023;31:10-2.

2352-5126

© 2022 by the American Academy of Dermatology, Inc. Published by Elsevier, Inc. This is an open access article under the CC BY-NC-ND license (http://creativecommons.org/licenses/by-nc-nd/4.0/).

https://doi.org/10.1016/j.jdcr.2022.11.001

Answers:

- **A.** Neurofibromatosis type 1 Incorrect. Neurofibromatosis type 1 is characterized by multiple café au lait macules, intertriginous freckling, and multiple cutaneous neurofibromas.
- **B.** Birt-Hogg-Dubé syndrome Incorrect. Birt-Hogg-Dubé syndrome is characterized by multiple fibrofolliculomas, hamartomas of the hair follicle, mostly situated on the head and upper body.
- **C.** Brooke-Spiegler syndrome Correct. Brooke-Spiegler syndrome is a rare autosomal dominant disorder characterized by the presence of various adnexal tumors including multiple cylindromas, trichoepitheliomas, and spiradenomas.³ In our case, due to the rarity of multiple eccrine spiradenomas and the unusual appearance in childhood, genetic testing for Brooke-Spiegler syndrome was performed, with a negative result.
- **D.** Cowden syndrome Incorrect. Cowden syndrome is characterized by multiple hamartomas of the skin and mucosa.
- **E.** Sturge-Weber syndrome Incorrect. Sturge-Weber syndrome is characterized by vascular malformations on the face and brain.

Question 3: What is the most appropriate treatment for this patient?

- A. Radiotherapy
- B. Surgical excision
- **C.** Chemotherapy
- **D.** Antibiotics
- E. No treatment

Answers:

- **A.** Radiotherapy Incorrect. Radiotherapy has been proposed as a potential treatment; however, it is definitely not the treatment of choice in benign lesions.
- **B.** Surgical excision Correct. Although rare, malignant transformation of eccrine spiradenoma has been described. The latency period before such transformation is extremely variable, ranging from 6 months to 70 years. Typical signs of transformation are rapid growth, erythema, tenderness, ulceration, and bleeding. For this reason, radical surgical excision is considered the gold standard for the treatment of eccrine spiradenoma, with low rates of recurrence.
- **C.** Chemotherapy Incorrect. Chemotherapy is not required in benign eccrine spiradenoma.
- **D.** Antibiotics Incorrect. Bacteria are not involved in the pathogenesis of eccrine spiradenoma.
- **E.** No treatment Incorrect. Eccrine spiradenoma is a benign tumor, but malignant transformation has been described, so complete excision is recommended.

Conflicts of interest

None disclosed.

REFERENCES

- Dhua S, Sekhar DR. A rare case of eccrine spiradenomatreatment and management. Eur J Plast Surg. 2016;39:143-146.
- Yoshida A, Takahashi K, Maeda F, Akasaka T. Multiple vascular eccrine spiradenomas: a case report and published work review of multiple eccrine spiradenomas. J Dermatol. 2010;37(11):990-994.
- 3. Rathi M, Awasthi S, Budania SK, Ahmad F, Dutta S, Kumar A. Brooke-spiegler syndrome: a rare entity. *Case Rep Pathol.* 2014;2014:231895.
- Andreoli MT, Itani KM. Malignant eccrine spiradenoma: a metaanalysis of reported cases. Am J Surg. 2011;201(5):695-699.