Learn how to use

iPSC-derived Microglia to study Neurodegeneration



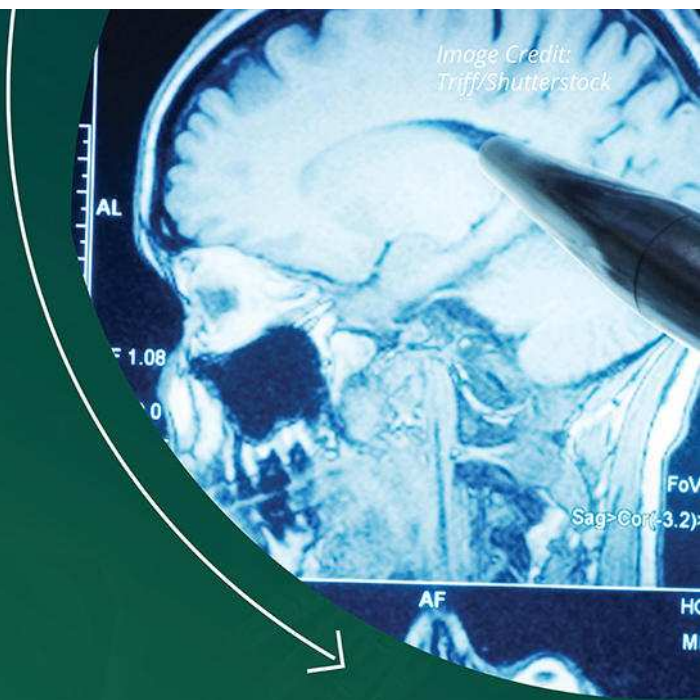

Webinar Details:
December 5, 2017
12:00 PM EST

Register Here

A *loss-of-function* homozygous mutation in *DDX59* implicates a conserved DEAD-box RNA helicase in nervous system development and function

Vincenzo Salpietro^{1*}, Stephanie Efthymiou^{1*}, Andreea Manole¹, Bhawana Maurya², Sarah Wiethoff¹, Balasubramaniam Ashokkumar^{1,3}, Maria Concetta Cutrupi⁴, Valeria Dipasquale⁴, Sara Manti⁴, Juan A. Botia^{1,5}, Mina Ryten¹, Jana Vandrovcova¹, Oscar D. Bello⁶, Conceicao Bettencourt^{1,6}, Kshitij Mankad⁷, Ashim Mukherjee²,

Mousumi Mutsuddi^{2§}, Henry Houlden^{1§}

¹*Department of Molecular Neuroscience, Institute of Neurology, University College London, London WC1N 3BG, UK*

²*Department of Molecular and Human Genetics, Banaras Hindu University, Varanasi 221005, India*

³*Department of Genetic Engineering, School of Biotechnology, Madurai Kamaraj University, Madurai 625021, India*

⁴*Department of Paediatrics, University of Messina, Messina 98125, Italy*

⁵*Department of Information and Communications Engineering, University of Murcia University of Murcia, Murcia 30100, Spain*

⁶*Department of Clinical and Experimental Epilepsy, Institute of Neurology, University College London, London WC1N 3BG, UK*

⁷*Department of Neuroradiology, Great Ormond Street Hospital for Children, London WC1N 3JH, UK*

*These authors have equally contributed to this work

§ These authors are co-corresponding authors

This article has been accepted for publication and undergone full peer review but has not been through the copyediting, typesetting, pagination and proofreading process, which may lead to differences between this version and the [Version of Record](#). Please cite this article as [doi: 10.1002/humu.23368](#).

This article is protected by copyright. All rights reserved.

Corresponding authors:

Mousumi Mutsuddi, PhD

Department of Molecular and Human Genetics,
Banaras Hindu University, Varanasi 221005 India
Phone: +91-542-2307637

Henry Houlden, MD, PhD

Department of Molecular Neuroscience,
UCL Institute of Neurology,
London WC1N 3BG, UK
Phone: +44 (0) 203448 4069

Abstract

We report on a homozygous frameshift deletion in *DDX59* (c.185del: p.Phe62fs*13) in a family presenting with oro-facio-digital syndrome phenotype associated to a broad neurological involvement characterized by microcephaly, intellectual disability, epilepsy, and white matter signal abnormalities associated with cortical and sub-cortical ischemic events. *DDX59* encodes a DEAD-box RNA helicase and its role in brain function and neurological diseases is unclear. We showed a reduction of mutant cDNA and perturbation of SHH signalling from patient-derived cell lines; furthermore, analysis of human brain gene expression provides evidence that *DDX59* is

enriched in oligodendrocytes and might act within pathways of leukoencephalopathies associated genes. We also characterized the neuronal phenotype of the *Drosophila* model using mutant *mahe*, the homologue of human *DDX59*, and showed that *mahe* loss-of-function mutant embryos exhibit impaired development of peripheral and central nervous system. Taken together, our results support a conserved role of this DEAD-box RNA helicase in neurological function.

Words: 150

Key words: DEAD-box RNA Helicase; *DDX59*; *mahe*; leukoencephalopathy; NOTCH signaling; Sonic Hedgehog signaling

Postaxial polydactyly (PAP) is the occurrence of a supernumerary sixth digit of the hand and/or the feet, and can be observed in the context of several clinically and molecularly heterogeneous genetic disorders (Malik, 2014). The occurrence of PAP and intellectual disability (ID) is often due to mutations in genes involved in ciliogenesis (e.g., *BBS2*, *WDPCP*, *KIAA0586*, *TCTN1*, *TCTN2*, *MKSI*, *TMEM67*, *CC2D2A*) and most of the times these phenotypes are associated with a wide array of multiple, variable (e.g., skeletal, ophthalmological, hepatic, renal, and genitourinary) abnormalities (Castilla et al., 1998; Bruel et al., 2017). However, the combination of autosomal recessive PAP and neurological involvement in the absence of other symptoms is very rare, with few families reported in the literature as Oliver syndrome (OS; MIM# 258200), a rare distinct clinical phenotype with no causative gene yet identified (Oliver, 1940; Stevenson & Wilkes, 1983, Salpietro et al., 2005). Using a whole exome sequencing (WES) approach we investigated an Italian family previously reported as having OS (Salpietro et al., 2005). The two probands presented a typical orofaciodigital syndrome phenotype with PAP, subtle midline anomalies (i.e., cleft lip) and distinctive facial features. In addition, they also had an heterogeneous neurological involvement which included delay of developmental milestones, ID, infantile-onset seizures, lower limbs weakness and neuropathy, and adult-onset white matter signal abnormalities associated to episodes of ischemic strokes (Figure 1A; G-Q). There was no history of previous neurological or genetic diseases in the family and the pedigree suggested an autosomal recessive inheritance (Figure 1A). After institutional review board approval of this study and informed consent from the family, we collected blood samples from the patients and their parents, and extracted DNA using standard procedures. To investigate the genetic cause of the disease, WES was performed in both the affected siblings (Figure 1A, II-1 and II-2). Nextera Rapid Capture Enrichment kit (Illumina) was used according to the manufacturer instructions. Libraries were sequenced on an Illumina HiSeq3000 using a 100-bp paired-end reads protocol. Sequence alignment to the human reference genome (UCSC hg19), and variants calling and annotation was performed as described elsewhere (Mencacci et al., 2016). In total, 83,572,847

(II-1) and 81,527,162 (II-2) unique reads were generated. Only indels and non-synonymous exonic/splicing variants shared by the two probands were kept and further filtered. In accordance with the pedigree and phenotype, priority was given to rare variants [$<1\%$ in public databases, including 1000 Genomes project, NHLBI Exome Variant Server, Complete Genomics 69, and Exome Aggregation Consortium (ExAC v0.2)] that were fitting a recessive model (i.e., homozygous or compound heterozygous), and/or located in genes previously associated with neurological phenotypes or postaxial polydactyly (Verma PK and El-Harouni AA., 2015; Deng H et al., 2015). After applying the above filtering criteria, no plausible shared compound heterozygous variants were identified by WES; there were however 3 genes carrying rare (likely) damaging variants, according to guidelines for variants interpretation (Richards et al., 2015), which were homozygous in both probands (Supplementary Table S1). Two out of these 3 three variants were missense changes not consistent with the phenotype and also identified in additional (non-affected) individuals from our in-house exome database, containing over 4,000 exomes. A homozygous frameshift deletion in *DDX59* (NM_001031725.4: c.185del: p.Phe62fs*13) emerged as the most likely explanation for the disease pathogenesis; this is also supported by a more severe impact of the mutation on protein function (truncating vs. missense) and an existing report previously linking *DDX59* (MIM# 615464) to a similar (albeit milder) phenotype of Orofaciodigital syndrome type V (OFD5; MIM# 174300) with PAP and ID (Shamseldin et al., 2013). Also, that study shows expression patterns and indicates a likely important role of this gene in midline development and the nervous system (Shamseldin et al., 2013). Segregation analysis performed by traditional Sanger sequencing confirmed the mutation homozygous in the two affected siblings and heterozygous in both their parents. The identified *DDX59* homozygous variant (NM_001031725.4: c.185del: p.Phe62fs*13) was submitted to the Leiden Open Variation Database (www.lovd.nl/; variant ID #0000221973). Patient 1 (Fig. 1A, II-1) was the first born from healthy parents, non-consanguineous for their account. Family history was unremarkable, except for three prior spontaneous miscarriages. The pregnancy was

complicated by intrauterine growth retardation (IUGR). Delivery at term was normal, with a weight at birth of 2,350 g (<3rd centile), length of 47 cm (3rd centile), and occipital-frontal circumference of 32 cm (5th centile). APGAR scores were 6 and 9 at 1 and 5 min, respectively. He had bilateral postaxial extra-digits on his hands that were surgically removed in his late childhood. He also had bilateral cutaneous syndactyly of fingers 2–5, clinodactyly of the fifth fingers, and fingertip pads. His lower limbs were normal. Since the first months of life, he developed generalized seizures, which were controlled by anticonvulsant drugs. Developmental milestones were delayed and the patient showed cognitive difficulties during childhood, with an I.Q. of 70 (Terman-Merrill scale) measured at the age of 9 years. For these reasons, he has undergone developmental and speech therapies since the age of 3 years. At the age of 17 years his height was 165 cm (3rd centile), weight was 67 kg (50th centile), and head circumference 53 cm (10th centile). He had distinctive facial features, including prominent thick eyebrows, malocclusion, high-arched palate, and rounded prominent jaw (1G-H). A cerebral magnetic resonance imaging (MRI) disclosed thinning of the cerebral cortex in front of the ventricular collateral trigone (not shown). Wakefulness electroencephalograms (EEG) showed diffuse high amplitude slow waves intermingled with sharp waves or spikes. Since early adulthood he started to complain of migraine. As part of his neurological presentation, he also presented lower limbs weakness and some walking difficulties. At the age of 30, after an episode of loss of consciousness associated to generalized seizures, he underwent a follow-up brain MRI scan which showed diffuse white matter signal abnormalities and multifocal cortical-subcortical infarcts involving both cerebral hemispheres (Figure 1 P-Q). Extensive metabolic and genetic investigations, which included array comparative genome hybridization (array-CGH) and panel sequencing for 22 leukoencephalopathies-associated genes, were performed and fully reported as normal. Patient 2 was the younger sister of Patient 1 (Fig. 1A, II-2). Pregnancy was uncomplicated, and delivery at term was normal. Her birth weight was 2,850 g (10th centile), length was 47 cm (3rd centile), and occipital-frontal circumference was 33 cm (10th centile). Her

APGAR scores were 8 and 9, at 1 and 5 min, respectively. Since 4 months of age she developed generalized tonic-clonic seizures, which were controlled by anticonvulsant drugs. She had postaxial polydactyly of the left hand, with a camptodactylous extra digit, bilateral clinodactyly of the fifth fingers, cutaneous syndactyly of fingers 2–5, and prominent fingertip pads (Fig. 1L–M). Postaxial polydactyly was also present on the right foot, with bilateral brachydactyly of toes 3–5. She also had malocclusion, high-arched palate, and thoracic right convex lateral scoliosis. Similarly to her brother, the psychomotor development was delayed, with an I.Q. of 68 (Terman-Merrill scale) at the age of 7 years. She also had speech difficulties. At the age of 13 years, her height was 137 cm (3rd centile), weight was 34 kg (10th centile), and occipital-frontal circumference was 50 cm (<3rd centile). Extensive laboratory tests, including metabolic studies, karyotype, array-CGH and FRAXA analyses were normal. A cerebral MRI showed thinning of the cerebral cortex in front of the ventricular collateral trigone (not shown). A follow-up MRI performed at the age of 21 years showed signal abnormalities in the sub-cortical and deep white matter of both cerebral hemispheres, with more focal cortical-subcortical gliosis in the right frontal lobe (Figure 1 N–O). She presented with weakness of the lower limbs and motor nerve conduction studies showed a mild reduction of motor conduction velocities with peroneal amplitude of 2.4 mV, and conduction velocity of 42.9 m/s [low limits (3rd per age and height): amplitude (mV) 2.6, conduction velocity (m/s) 43], suggesting a mild axonal neuropathy. To investigate the functional impact of the identified truncating mutation in *DDX59* we performed a reverse-transcriptase polymerase chain reaction (RT-PCR) using lymphoblastoid cell lines derived from patients and an age-matched control. Semiquantitative PCR (semi-qPCR) was performed in 50-μL reaction volume prepared by combining the cDNA template, gene-specific primers (F 5'-GATGTTCCCGTTGATGCTGT-3' and R 5'-GAGCTTTATTTCGAGAGCAAACT-3'), nuclease-free water, and SYBR Green Master Mix. The PCR reaction conditions were: one cycle of 94°C for 4 mins, followed by 37 cycles of 94°C for 45 s, 54°C for 45 s, and 72°C for 50 s. In semi-qPCR experiments, all measurements were

made in triplicate, and GAPDH was used as an endogenous reference gene, with amplification under the same conditions. The PCR products were then loaded in a 1% agarose gel, and densitometry analysis was carried out. According to in-silico predictions, the homozygous single base deletion (c.185delT; p.Phe62fs*13) in *DDX59* would either lead to an early truncation of the protein or cause non-sense mRNA decay (NMD). The semi-qPCR from patients and an age-matched control's lymphoblastoid cell lines did not show complete NMD, although there was a reduction of the mutant cDNA transcript compared to wild-type controls (Figure 1C, D). *DDX59* encodes for a putative RNA helicase belonging to the DEAD-box family of proteins. These proteins are involved in various aspects of RNA metabolism through the evolutionary conserved ATP-binding domain, a core element which contains active motifs (PTRELA, TPGR and DEAD) required for the helicase activity (Rocak & Linder, 2004; Jarmoskaite & Russell, 2014). The exact role in nervous system and neurological disease of *DDX59* is unknown. The gene has 8 exons, its transcript (ENST00000331314.6) contains 2289 nucleotides and the encoded protein is 619 amino acids long. The c.185del of a single T nucleotide results in a frameshift at amino-acid residue 62, generating a premature stop codon 13 amino acids downstream and a truncated protein with the helicase ATP- binding and C-terminal domains (and the evolutionary conserved active motifs PTRELA, TPGR and DEAD) being omitted (Figure 1 E-F). Homozygous mutations in *DDX59* were reported in only two studies so far, with 2 Arab and 2 Pakistani families presenting an orofaciodigital syndrome phenotype (with distinctive facial features and digital and midline abnormalities) associated to ID (Shamseldin et al., 2013; Faily S et al., 2017). The functional analysis in the original study from Shamseldin et al. (2013) showed that Dead-Box 59 RNA Helicase is involved in the Sonic Hedgehog Homolog (SHH) signaling, a pathway known to be crucial in ciliogenesis (Metin C et al., 2014). We used western blot assay to measure the SHH protein from patients- and control- derived lymphoblastoid cell lines (detailed experiments are described in the Supplementary Section). Results showed a slight increase of the SHH protein in the patients (more significant in the eldest sibling) compared to the age-matched control

(Supplementary Figure S1), suggesting a possible downstream perturbation of the Hedgehog pathway due to loss-of-function mutation in *DDX59*. To better understand the white matter and sub-cortical changes as part of the neurological phenotype of this family, we analyzed *DDX59* expression in the human central nervous system (CNS) using genome wide transcriptomic data generated from control post-mortem human brain tissues as previously described (Bettencourt et al., 2016). This allowed us to confirm high brain expression of *DDX59* (Supplementary Figure S2) and to use weighted gene co-expression network analysis (WGCNA) to identify a module of genes highly co-expressed with the gene. Interestingly, *DDX59* expression was significantly enriched in the white matter co-expression module (p-value = 7.20×10^{-12} , Supplementary Tables S2 and S3). Given the significant cortical and sub-cortical (white matter) signal abnormalities we also investigated the *DDX59*-containing white matter module and demonstrated significant enrichment of genes associated with leukoencephalopathy (p-value = 0.033; Supplementary Figure S3). In order to better delineate the neurological phenotype of our patients we investigated the role in neuronal development of the loss-of-function mutant *mahe*, the *Drosophila* homologue of human *DDX59*. *Drosophila* stocks used for analysis were *w¹¹¹⁸* (wild type), *mahe^{EPI347}* (hypomorphic allele for *mahe*), and EP^{*Δmahe*} d08059 (null mutant for *mahe*). Embryo collection and immunostaining was done as described previously (Surabhi et al., 2015). Primary antibodies used were rabbit anti-Mahe, 1:300; rat anti-ELAV, 1:200; and mouse anti-22c10, 1:100. Secondary antibodies used were goat anti-rabbit antibody alexafluor-555, 1:200; goat anti-mouse antibody alexafluor-488, 1:200; and goat anti-rat antibody conjugated with FITC at 1:100 dilution. Immunostained embryos were examined with a Zeiss (Thornwood, NY) LSM 510 Meta laser scanning confocal microscope to visualize neuronal morphology and axonal projections. Significant defects in both peripheral nervous system as well as in the developing ventral nerve cord of the *mahe* mutant embryos (Stage-15) were seen in comparison to those of wild type embryos (Figure 2). In addition, we carried out a survival assay using homozygous hypomorphic allele *mahe^{EPI347}*, and observed shortened life span of viable mutant flies in

comparison to wild-type flies (Figure 2). Ciliopathies include several partially overlapping syndromes (e.g., Joubert syndromes, Bardet–Biedl syndromes) all characterized by pronounced neurodevelopmental features with significant abnormalities in central nervous system (Lee JE et al., 2011). Paralleling the patient's symptoms harbouring mutation in *DDX59*, loss-of-function mutants of *mahe* also shows strong perturbation of the developing CNS, where a massive disorganization of the midline longitudinal axons were observed (Figure 2). Of note, pathological phenotypes of the peripheral nerves have been reported in some ciliopathies (Tan PL et al., 2007); thus, peripheral nervous system defects we observed in *mahe* mutant embryos may be because of a similar outcome. Severe loss or incomplete ventral cord along with gaps observed in *mahe* null embryos reflects similar brain malformation phenotype like that of ciliopathy associated syndromes. Unlike *mahe* mutants which have isogenized genetic background, human patients may have additional variants in genes which could modify the neurological phenotype associated with biallelic loss of *DDX59*.

Of importance, RNA helicases from the DEAD-box family are found in almost all organisms and have crucial roles in many aspects of RNA metabolism, including transcription, pre-mRNA splicing, translation initiation, RNA transport and decay (Rocak S & Linder P, 2004; Jarmoskaite & Russell, 2014). Despite their importance in cellular processes and involvement in several molecular pathways, only relatively few examples of mutations in DEAD-box RNA helicase genes have been reported so far in association to monogenic human diseases and none of them with biallelic truncating mutations (Shamseldin et al., 2013; Jang et al., 2015). In our family the two patients presented autosomal recessive postaxial polydactyly associated with a complex neurological involvement. They had global neurodevelopmental delay and episodes of generalized seizures with onset in the first months of life. They both presented small OFC since birth, similarly to the patients recently reported by Faily et al. (2017). Proband II.1 presented since early adulthood diffuse white matter signal abnormalities associated with sub-cortical ischemic changes, Proband II.2 showed brain MRI features similar to her brother and EMG

features of mild peripheral (axonal) neuropathy. Notably, the adult-onset abnormal findings on brain imaging observed in the two patients resemble those reported in CADASIL syndrome, caused by mutations in the *NOTCH3* gene, although the white matter involvement in the latter consist in a more confluent leukoencephalopathy pattern, which is associated with episodes of recurrent ischemic strokes often progressing to subcortical dementia (Di Donato et al., 2017). Importantly, our findings further strenghtened the association of *DDX59* biallelic variants with OFD syndrome characterized by the variable combination of digital/midline abnormalities, distinctive facial features and ID. However, the homozygous mutations reported by Shamseldin et al. (2013) were missense variants (c.1100T>G: p.Val367Gly; c.1600G>A: p.Gly534Arg) and the mutation recently described by Faily et al. (2017) affected a stop codon (c.1859G>T: p.*620Leuext*22) extending the protein product, whereas the homozygous mutation we identified in the present study lead to an early truncation of the protein, likely explaining the more severe phenotype including the complex heterogeneous neurological involvement. Interestingly, our functional analysis of the *Drosophila* model clearly showed that *mahe* null embryos exhibit highly disorganised neuron clusters and axonal projections, loss or incomplete ventral nerve cord, and also show shortened lifespan. In conclusion, our study indicates a vital role of the RNA helicase *mahe* for nervous system development and function in *Drosophila*, and is also required to maintain normal lifespan. The same function must be conserved across species, thus supporting deleterious neurological consequences of *DDX59* biallelic truncating mutations in humans. Further work remains to be done in fully understanding the role of this gene as well as other conserved DEAD-box RNA helicases in brain development and function, and human neurological diseases.

CONFLICT OF INTEREST

The authors declare no conflict of interest.

ACKNOWLEDGEMENTS

We gratefully acknowledge the family for the enthusiastic collaboration to this study.

This study was supported in part by The Wellcome Trust in equipment and strategic award (Synaptopathies) funding (WT093205 MA and WT104033AIA). The work on *Drosophila* was supported by the Department of Biotechnology, Government of India.

References

Bettencourt C, Forabosco P, Wiethoff S, Heidari M, Johnstone DM, Botía JA, Collingwood JF, Hardy J; UK Brain Expression Consortium (UKBEC), Milward EA, Ryten M, Houlden H. 2016. Gene co-expression networks shed light into diseases of brain iron accumulation. *Neurobiol Dis* 87:59-68.

Botía JA, Vandrovcova J, Forabosco P, Guelfi S, D'Sa K; United Kingdom Brain Expression Consortium, Hardy J, Lewis CM, Ryten M, Weale ME. 2017. An additional k-means clustering step improves the biological features of WGCNA gene co-expression networks. *BMC Syst Biol* 11(1):47.

Bruel AL, Franco B, Duffourd Y, Thevenon J, Jegu L, Lopez E, Deleuze JF, Doummar D, Giles RH, Johnson CA, Huynen MA, Chevrier V, Burglen L, Morleo M, Desguerrès I, Pierquin G, Doray B, Gilbert-Dussardier B, Reversade B, Steichen-Gersdorf E, Baumann C, Panigrahi I, Fargeot-Espaliat A, Dieux A, David A, Goldenberg A, Bongers E, Gaillard D, Argente J, Aral B, Gigot N, St-Onge J, Birnbaum D, Phadke SR, Cormier-Daire V, Eguether T, Pazour GJ, Herranz-Pérez V, Goldstein JS, Pasquier L, Loget P, Saunier S, Mégarbané A, Rosnet O, Leroux MR, Wallingford JB, Blacque OE, Nachury MV, Attie-Bitach T, Rivière JB, Faivre L, Thauvin-Robinet C. 2017. Fifteen years of research on oral-facial-digital syndromes: from 1 to 16 causal genes. *J Med Genet* 54(6):371-380

Castilla EE, Lugarinho R, da Graça Dutra M, Salgado LJ. 1998. Associated anomalies in individuals with polydactyly. *Am J Med Genet* 80(5):459-65

Deng H, Tan T, Yuan L. Advances in the molecular genetics of non-syndromic polydactyly. 2015. *Expert Rev Mol Med* 17:e18.

Di Donato I, Bianchi S, De Stefano N, Dichgans M, Dotti MT, Duering M, Jouvent E, Korczyn AD, Lesnik-Oberstein SA, Malandrini A, Markus HS, Pantoni L, Penco S, Rufa A, Sinanović O,

Stojanov D, Federico A. 2017. Cerebral Autosomal Dominant Arteriopathy with Subcortical Infarcts and Leukoencephalopathy (CADASIL) as a model of small vessel disease: update on clinical, diagnostic, and management aspects. *BMC Med* 15(1):41.

Faily S, Perveen R, Urquhart J, Chandler K, Clayton-Smith J. 2017. Confirmation that mutations in DDX59 cause an autosomal recessive form of oral-facial-digital syndrome: Further delineation of the DDX59 phenotype in two new families. *Eur J Med Genet* 60(10):527-532.

Forabosco P, Ramasamy A, Trabzuni D, Walker R, Smith C, Bras J, Levine AP, Hardy J, Pocock JM, Guerreiro R, Weale ME, Ryten M. 2013. Insights into TREM2 biology by network analysis of human brain gene expression data. *Neurobiol Aging* 34(12):2699-714

Jang MA, Kim EK, Now H, Nguyen NT, Kim WJ, Yoo JY, Lee J, Jeong YM, Kim CH, Kim OH, Sohn S, Nam SH, Hong Y, Lee YS, Chang SA, Jang SY, Kim JW, Lee MS, Lim SY, Sung KS, Park KT, Kim BJ, Lee JH, Kim DK, Kee C, Ki CS. Mutations in DDX58, which encodes RIG-I, cause atypical Singleton-Merten syndrome. 2015. *Am J Hum Genet* 96(2):266-74.

Jarmoskaite I & Russell R. RNA helicase proteins as chaperones and remodelers. *Annu Rev Biochem.* 2014;83:697-725.

Langfelder, P. & Horvath, S. 2008. WGCNA: an R package for weighted correlation network analysis. *BMC Bioinformatics* 9:559 Malik S. 2014. Polydactyly: phenotypes, genetics and classification. *Clin Genet* 85(3):203-12.

Lee JE, Gleeson JG. 2011. Cilia in the nervous system: linking cilia function and neurodevelopmental disorders. *Curr Opin Neurol* 24(2):98-105.

Mencacci NE, Kamsteeg EJ, Nakashima K, R'Bibo L, Lynch DS, Balint B, Willemsen MA, Adams ME, Wiethoff S, Suzuki K, Davies CH, Ng J, Meyer E, Veneziano L, Giunti P, Hughes D, Raymond FL, Carecchio M, Zorzi G, Nardocci N, Barzaghi C, Garavaglia B, Salpietro V, Hardy J, Pittman AM, Houlden H, Kurian MA, Kimura H, Vissers LE, Wood NW, Bhatia KP.

2016. De Novo Mutations in PDE10A Cause Childhood-Onset Chorea with Bilateral Striatal Lesions. *Am J Hum Genet* 98(4):763-71.

Métin C, Pedraza M. 2014. Cilia: traffic directors along the road of cortical development. *Neuroscientist* 20(5):468-82

Oliver CP. 1940. Recessive polydactylism associated with mental deficiency. *J. Hered* 31: 365-367

Parikh S, Bernard G, Leventer RJ, van der Knaap MS, van Hove J, Pizzino A, McNeill NH, Helman G, Simons C, Schmidt JL, Rizzo WB, Patterson MC, Taft RJ, Vanderver A; GLIA Consortium. 2015. A clinical approach to the diagnosis of patients with leukodystrophies and genetic leukoencephelopathies. *Mol Genet Metab* 114(4):501-15

Ramasamy A, Trabzuni D, Guelfi S, Varghese V, Smith C, Walker R, De T; UK Brain Expression Consortium; North American Brain Expression Consortium, Coin L, de Silva R, Cookson MR, Singleton AB, Hardy J, Ryten M, Weale ME. 2014. Genetic variability in the regulation of gene expression in ten regions of the human brain. *Nat Neurosci* 17(10):1418-28

Reimand J, Kull M, Peterson H, Hansen J, Vilo J. 2007. g:Profiler--a web-based toolset for functional profiling of gene lists from large-scale experiments. *Nucleic Acids Res* 35(Web Server issue):W193-200

Richards S, Aziz N, Bale S, Bick D, Das S, Gastier-Foster J, Grody WW, Hegde M, Lyon E, Spector E, Voelkerding K, Rehm HL; ACMG Laboratory Quality Assurance Committee. 2015. Standards and guidelines for the interpretation of sequence variants: A joint consensus recommendation of the American College of Medical Genetics and Genomics and the Association for Molecular Pathology. *Genet Med* 17(5) 405–424.

Rocak S & Linder P. 2004. DEAD-box proteins: the driving forces behind RNA metabolism. *Nat Rev Mol Cell Biol* 5(3):232-41

This article is protected by copyright. All rights reserved.

Salpietro CD, Briuglia S, Bertuccio G, Rigoli L, Mingarelli R, Dallapiccola B. 2005. Report of a third family with Oliver syndrome. *Am J Med Genet* 139A:159-161

Shamseldin HE, Rajab A, Alhashem A, Shaheen R, Al-Shidi T, Alamro R, Al Harassi S, Alkuraya FS. 2013. Mutations in DDX59 implicate RNA helicase in the pathogenesis of orofaciodigital syndrome. *Am J Hum Genet.* 93(3):555-60.

Shannon P, Markiel A, Ozier O, Baliga NS, Wang JT, Ramage D, Amin N, Schwikowski B, Ideker T. 2003. Cytoscape: a software environment for integrated models of biomolecular interaction networks. *Genome Res* 13(11):2498-504.

Stevenson RE & Wilkes G. 1983. Polydactyly and mental retardation in siblings. *Proc Greenwood Genet Center* 2:20–22.

Surabhi S, Tripathi BK, Maurya B, Bhaskar PK, Mukherjee A, Mutsuddi M. 2015. Regulation of Notch Signaling by an Evolutionary Conserved DEAD Box RNA Helicase, Maheshvara in *Drosophila melanogaster*. *Genetics* 201(3):1071-85

Søndergaard CB, Nielsen JE, Hansen CK, Christensen H. 2017. Hereditary cerebral small vessel disease and stroke. *Clin Neurol Neurosurg* 155, 45–57

Tan PL, Barr T, Inglis PN, Mitsuma N, Huang SM, Garcia-Gonzalez MA, Bradley BA, Coforio S, Albrecht PJ, Watnick T, Germino GG, Beales PL, Caterina MJ, Leroux MR, Rice FL, Katsanis N. 2007. Loss of Bardet Biedl syndrome proteins causes defects in peripheral sensory innervation and function. *Proc Natl Acad Sci* 104(44):17524-9.

Umm-e-Kalsoom, Basit S, Kamran-ul-Hassan Naqvi S, Ansar M, Ahmad W. 2012. Genetic mapping of an autosomal recessive postaxial polydactyly type A to chromosome 13q13.3-q21.2 and screening of the candidate genes. *Hum Genet* 131(3):415-2

Verma PK & El-Harouni AA. 2015. Review of literature: genes related to postaxial polydactyly.

Accepted Article

Legends for figures

Figure 1. Family tree, Sanger sequencing, and *DDX59* mutation analysis.

(A) Pedigree from the Family. (B) Electropherograms of 1 carrier parent (I.1) and 1 index case (II.1) with the heterozygous and homozygous c.185delT *DDX59* variant, respectively. (C) Reverse transcription polymerase chain reaction (PCR) amplifying the mutant cDNA transcript from mRNA extracted from the immortalized lymphoblastoid cell lines of the two affected siblings and a wild-type (age-matched) control (CTRL). (D) Analysis of the semiquantitative PCR using the densitometry software ImageJ after normalization relative to a housekeeping gene (GAPDH) and calculation using a relative relationship method. (E) Ddx59 protein representative. (F) Multiple-sequence alignment showing complete conservation of DEAD-BOX RNA Helicase active domains (PTRELA, TPGR, DEAD) sequence across *DDX59*, Mahe and the other Mahe homologues (*DDX5*, *DDX17*, *DDX43*).

(G) Patient II.1 at the age of 19 years, note the prominent, thick eyebrows, malocclusion, high-arched palate, and rounded and prominent jaw. (H) Patient II.1 at the age of 29 years. (I) Patient II.1, note the subtle midline defect. (J) Patient II.2 at the age of 13 years, note the distinctive facial features similar to her elder brother. (K) Patient II.2 at the age of 24 years. (L) Left hand postaxial polydactyly and camptodactyly of Patient II.2 at the age of 13 years. (M) Skeletal X-ray of the hands of Patient II.2 at the age of 13 years. (N) Brain MRI of Patient II.2, note in the coronal scan the diffuse white matter hyperintensities.

(O, P, Q) Magnetic resonance imaging (MRI) of the brain of Patient II.1 at the age of 27 after a stroke-like episode; note in the axial scans the diffuse subcortical infarction in the right hemisphere mainly involving fronto-parietal lobes; also note the diffuse white matter hyperintensities.

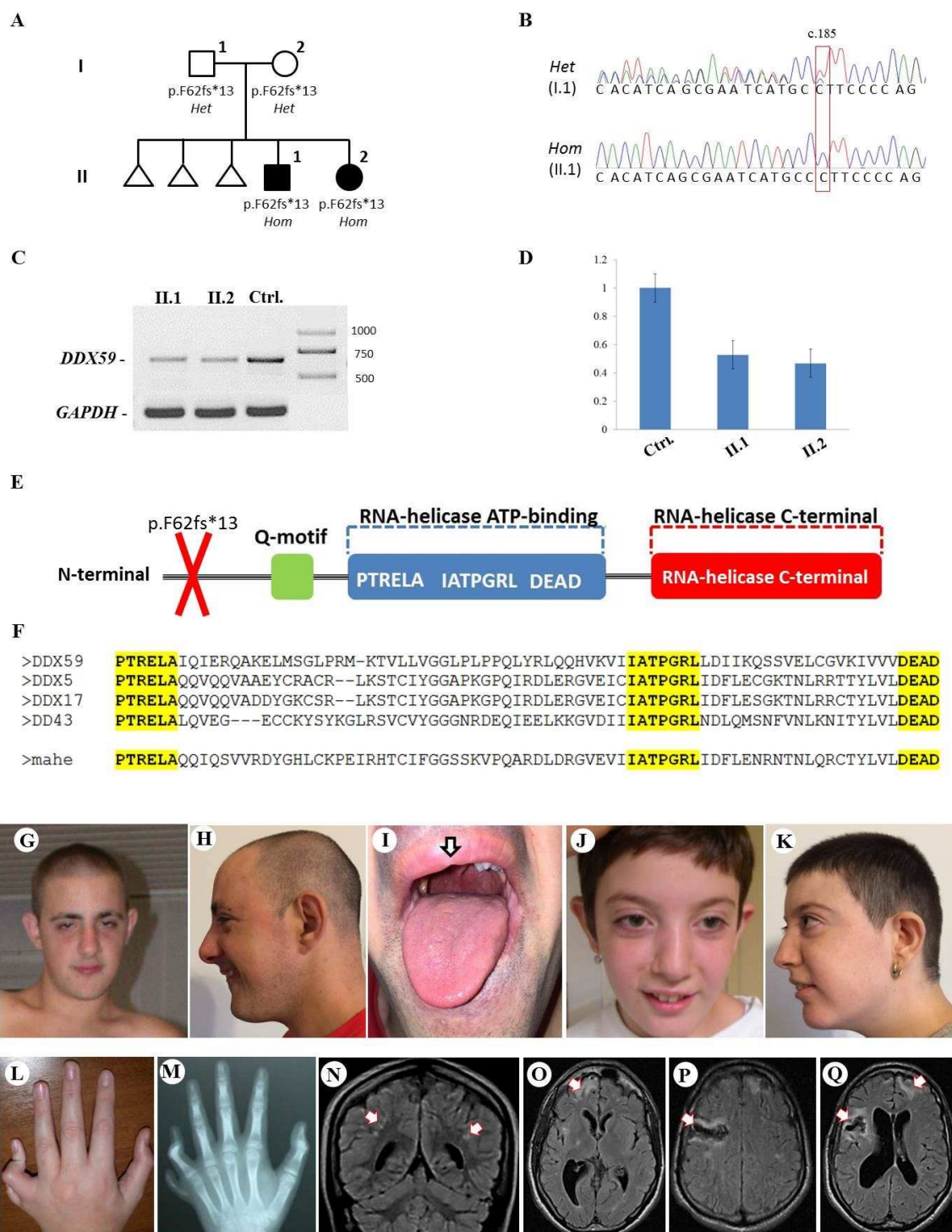

Figure 2. Neurological features of Mahe loss-of-function embryos

Mutations in *mahe*, the *Drosophila* homologue of *DDX59* reduces lifespan and also displays neuronal defects (A) *mahe*^{EP1347} hypomorphic alleles were assayed for lifespan, graph represents shortened life span of mutants in comparison to that of *w*¹¹¹⁸ (wild-type). (B-M) Stage 15 embryos immunostained with anti-ELAV and 22C10, both of which are neuronal markers, were used to visualize the developing nervous system and DAPI was used to mark the nucleus. (B, C, D and H, I, J) Wild-type embryos showing normal peripheral nervous system and ventral nerve cord development along with *mahe* expression. (E, F, G and K, L, M) *EP*^{Δ*mahe* d08059} (*mahe* null) embryos showing absence of Mahe protein and neuronal markers revealed severe defects (arrows) like gap in ventral nerve cord and gross disorganization in peripheral nervous system during embryonic nervous system development.

