

Case Report

MELAS Syndrome with Cardiac Involvement: A Multimodality Imaging Approach

**Sara Seitun,¹ Laura Massobrio,² Anna Rubegni,³ Claudia Nesti,³
Margherita Castiglione Morelli,¹ Sara Boccalini,¹ Athena Galletto Pregliasco,¹
Irilda Budaj,¹ Luca Deferrari,⁴ Gian Marco Rosa,^{2,5} Fabrizio Montecucco,^{5,6}
and Alberto Valbusa⁴**

¹Department of Radiology and Interventional Radiology, IRCCS AOU San Martino, IST Genova, Largo Benzi 10, 16100 Genova, Italy

²Clinic of Cardiovascular Disease, University of Genoa, Viale Benedetto XV n6, 16143 Genova, Italy

³Neuromuscular and Molecular Medicine Unit, IRCCS Stella Maris Foundation, Pisa, Italy

⁴Division of Cardiology, IRCCS AOU San Martino, IST Genova, Largo Benzi 10, 16100 Genova, Italy

⁵IRCCS AOU San Martino, IST Genova, Largo Benzi 10, 16100 Genova, Italy

⁶First Clinic of Internal Medicine, Department of Internal Medicine, University of Genoa, Viale Benedetto XV n6, 16143 Genova, Italy

Correspondence should be addressed to Fabrizio Montecucco; fabrizio.montecucco@unige.it

Received 13 August 2016; Accepted 22 September 2016

Academic Editor: Kenei Shimada

Copyright © 2016 Sara Seitun et al. This is an open access article distributed under the Creative Commons Attribution License, which permits unrestricted use, distribution, and reproduction in any medium, provided the original work is properly cited.

A 49-year-old man presented with chest pain, dyspnea, and lactic acidosis. Left ventricular hypertrophy and myocardial fibrosis were detected. The sequencing of mitochondrial genome (mtDNA) revealed the presence of A to G mtDNA point mutation at position 3243 (m.3243A>G) in *tRNA^{Leu(UUR)}* gene. Diagnosis of cardiac involvement in a patient with Mitochondrial Encephalomyopathy, Lactic Acidosis, and Stroke-like episodes syndrome (MELAS) was made. Due to increased risk of sudden cardiac death, cardioverter defibrillator was implanted.

1. Introduction

Mitochondrial disease is a multisystem disorder with highly heterogeneous clinical pictures and can present at any age [1]. The disorder may affect virtually any organ and cause significant morbidity. The prevalence of mtDNA disease is estimated at 1:5000 individuals in Western populations, and 1:200 of healthy newborns harbour a potentially pathogenic mtDNA mutation [1]. The m.3243A>G mutation in the *MTTL1* gene (*tRNA^{Leu(UUR)}*) is one of the commonest mtDNA mutations and can cause several clinical phenotypes including, such as in the presented case, Mitochondrial Encephalomyopathy, Lactic Acidosis, and Stroke-like episodes syndrome (MELAS) [2–4]. Other common symptoms include seizures, cognitive impairment, muscle weakness and exercise intolerance, sensorineural hearing loss, cardiomyopathy, migraine, bowel dysmotility, and short stature [4]. According to a recent retrospective study, hearing

loss and diabetes were the most frequent clinical features, followed by stroke-like episodes [4]. In this context, genetic counseling is an important component of patient diagnosis [4].

2. Case Report

A 49-year-old man presented at emergency room with severe chest pain, dyspnea, and metabolic decompensation with lactic acidosis. Personal medical history was also characterized by mild developmental delay, short stature, hearing loss, renal and glycometabolic failure, lactic acidosis, and a family history of sudden death in two maternal relatives. Serial Troponin I was elevated and reached a peak value of 6.8 $\mu\text{g/L}$. Laboratory examinations revealed also a significantly increased BNP value (808 ng/L, normal value < 110 ng/L) and glucose level (852 mg/dL, normal value

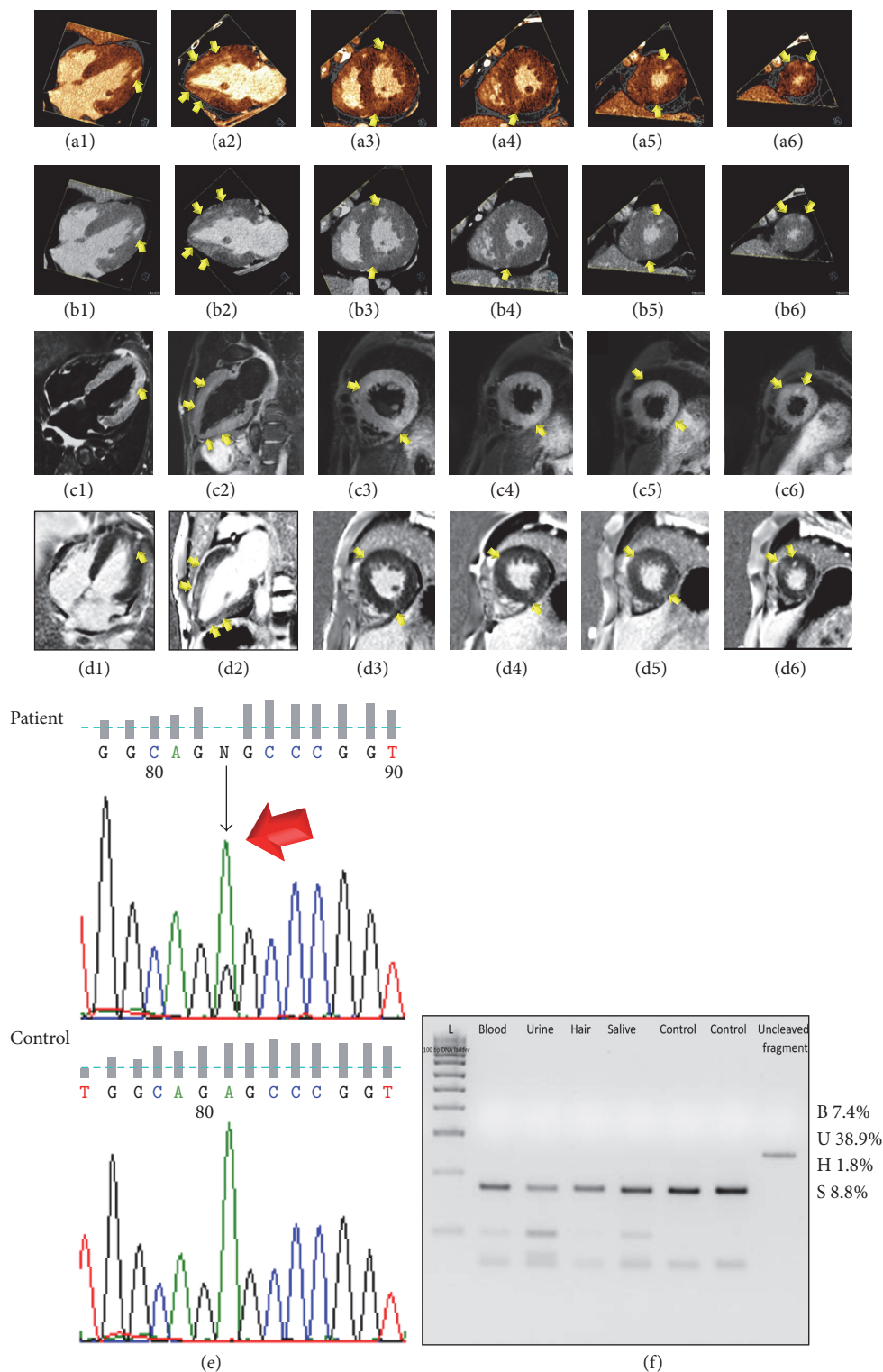

FIGURE 2: Color-coded (a1–a6) and merged gray-scale (b1–b6) late-enhancement Dual-Energy CT perfusion maps in four-chamber (a1, b1), two-chamber (a2, b2), and short-axis views from base to apex (a3–a6 and b3–b6, resp.) showing the left ventricular (LV) hypertrophy and diffuse, patchy, nonischemic (predominantly intramural), late-enhancement (arrows). T2-STIR MRI imaging (c1–c6) and phase sensitive T1-weighted inversion recovery late-enhancement MRI images (d1–d6) in four-chamber (c1, d1), two-chamber (c2, d2), and short-axis views from base to apex (c3–c6 and d3–d6, resp.) demonstrated diffuse, patchy, nonischemic (predominantly intramural) myocardial edema and late-enhancement consistent with necrosis/fibrosis with a high level of concordance with Dual-Energy CT. (e) Sequence chromatograph of the *tRNA^{Leu(UR)}* region flanking the m.3243A>G mutation (arrow) in blood sample from the proband and in a wild type sample (Ctr). (f) PCR-Restriction Fragment Length Polymorphism analysis showed the variable mutant load in patient's peripheral tissues. B: blood; U: urine; H: hair; S: saliva.

remodelling pattern is frequently found in MELAS-like patients. Furthermore, late gadolinium enhancement (LGE) at MRI, which reflects expansion of the myocardial interstitium caused by disperse interstitial fibrosis, partial myocardial disarray, and fibrous replacement of irreversibly injured myocytes, was present in 73% of patients ($n = 8/11$) with a diffuse, nonischemic (predominantly intramural), patchy pattern [9], such as in the presented case. Another interesting mechanism involved in the development of the LGE pattern observed in MELAS patients might be vessels leakage due to mitochondrial angiopathy, such as for stroke-like lesions [9]. The vasogenic effect translates into changes in microvascular permeability and extracellular edema formation that may in part contribute to the myocardial LGE [9]. That is in accordance with the presence of multifocal edema at the T2-STIR sequences [9]. In the current case, the reduction of myocardial mass of approximately 17% observed between cardiac-CT and cardiac-MRI was supposed to be related primarily to myocardial edema regression after supportive medical therapy, although different techniques and software applications between the two methods may in part explain that discrepancy.

Myocardial viability imaging by delayed-enhancement Dual-Energy CT is a recently introduced and promising technique that takes advantage of the fact that iodine, the typically used contrast material in CT, shows similar washout kinetics of gadolinium and has a very unique dual-energy absorption characteristic at different X-ray spectra. In this way, by generating color-coded perfusion map of iodine distribution, it is possible to enhance contrast resolution of CT imaging to achieve a better detection of iodine concentration within myocardial fibrotic scar [10]. This has allowed imaging of infarcted myocardium with a high level of concordance between CT and MRI. Similarly to other genetic cardiomyopathies (including hypertrophic cardiomyopathy), LGE detection may play an additional prognostic role in the risk stratification of MELAS patients since LGE has been related to worsening of LV function and adverse outcome [9, 11].

The current study highlights the importance of multi-modality imaging with echocardiography, cardiac-CT, and cardiac-MRI if there is any suspicion of cardiac involvement associated with a rare neurometabolic disorder. In such cases, integrated information derived by CT and MRI regarding the presence and distribution of coronary atherosclerosis, myocardial edema, and late-enhancement may have important therapeutic and prognostic consequences.

Ethical Approval

The authors have conformed to institutional ethical guidelines.

Consent

Consent was obtained from the patient included in the case report.

Competing Interests

The authors report no financial relationships or competing interests regarding the content herein.

Authors' Contributions

Sara Seitun and Laura Massobrio equally contributed to the study.

References

- [1] A. Karaa and A. Goldstein, "The spectrum of clinical presentation, diagnosis, and management of mitochondrial forms of diabetes," *Pediatric Diabetes*, vol. 16, no. 1, pp. 1–9, 2015.
- [2] N. Weiduschat, P. Kaufmann, X. Mao et al., "Cerebral metabolic abnormalities in A3243G mitochondrial DNA mutation carriers," *Neurology*, vol. 82, no. 9, pp. 798–805, 2014.
- [3] A. Corr, M. Gaughan, J. Moroney, and S. Looby, "MELAS, an important consideration in the adult population presenting with unusual and recurrent stroke-like episodes," *BMJ Case Reports*, 2014.
- [4] M. Mancuso, D. Orsucci, C. Angelini et al., "The m.3243A>G mitochondrial DNA mutation and related phenotypes. A matter of gender?" *Journal of Neurology*, vol. 261, no. 3, pp. 504–510, 2014.
- [5] R. H. Fryer, J. M. Bain, and D. C. De Vivo, "Mitochondrial encephalomyopathy lactic acidosis and stroke-like episodes (MELAS): a case report and critical reappraisal of treatment options," *Pediatric Neurology*, vol. 56, pp. 59–61, 2016.
- [6] T. C. G. Vydt, R. F. M. de Coö, O. I. I. Soliman et al., "Cardiac involvement in adults with m.3243A>G MELAS gene mutation," *The American Journal of Cardiology*, vol. 99, no. 2, pp. 264–269, 2007.
- [7] A. Fayssol, "Heart diseases in mitochondrial encephalomyopathy, lactic acidosis, and stroke syndrome," *Congestive Heart Failure*, vol. 15, no. 6, pp. 284–287, 2009.
- [8] K. Nieman and U. Hoffmann, "Cardiac computed tomography in patients with acute chest pain," *European Heart Journal*, vol. 36, no. 15, pp. 906–914, 2015.
- [9] A. Florian, A. Ludwig, B. Stubbe-Dräger et al., "Characteristic cardiac phenotypes are detected by cardiovascular magnetic resonance in patients with different clinical phenotypes and genotypes of mitochondrial myopathy," *Journal of Cardiovascular Magnetic Resonance*, vol. 17, article 40, 2015.
- [10] R. Vliegthart, G. J. Pelgrim, U. Ebersberger, G. W. Rowe, M. Oudkerk, and U. J. Schoepf, "Dual-energy CT of the heart," *American Journal of Roentgenology*, vol. 199, no. 5, pp. S54–63, 2012.
- [11] P. M. Elliott, A. Anastakis, M. A. Borger et al., "2014 ESC Guidelines on diagnosis and management of hypertrophic cardiomyopathy: the Task Force for the Diagnosis and Management of Hypertrophic Cardiomyopathy of the European Society of Cardiology (ESC)," *European Heart Journal*, vol. 35, no. 39, pp. 2733–2779, 2014.

